

博士學位論文

心房細動患者における左心耳低位起始と
血栓塞栓症イベントの関連：多列検出器 CT を
用いた検討

近畿大学大学院
医学研究科医学系専攻
赤岩讓

同意書

平成25年12月9日

近畿大学大学院
医学研究科長 殿

共著者 栗田 隆志 (栗田)

共著者 安岡 良文 (安岡)

共著者 小竹 康仁 (小竹)

共著者 元木 康一郎 (元木)

共著者 山本 裕美 (山本)

共著者 岩永 善高 (岩永)

共著者 宮崎 俊一 (宮崎)

共著者 _____ ()

共著者 _____ ()

共著者 _____ ()

論文題目

Relation between low take-off of the left atrial appendage and thromboembolic events in patients with atrial fibrillation: evaluation with multi-detector CT.

下記の学位論文提出者が、標記論文を貴学医学博士の学位論文（主論文）

として使用することに同意いたします。

また、標記論文を再び学位論文として使用しないことを誓約いたします。

記

1. 学位論文提出者氏名

赤岩 讓

2. 専攻分野

医学系

循環器内科学

Doctoral Dissertation

Relation between low take-off of the left atrial appendage
and thromboembolic events in patients with atrial
fibrillation: evaluation with multi-detector CT

Yuzuru Akaiwa

Department of Medicine Major in Medical Sciences
Kinki University Graduate School of Medical Sciences
Division of Cardiology (Director : Prof. Shunichi Miyazaki)

December 2013

Relation between low take-off of the left atrial appendage and thromboembolic events in patients with atrial fibrillation : evaluation with multi-detector CT

Yuzuru Akaiwa, Takashi Kurita, Ryobun Yasuoka, Yasuhito Kotake,
Koichiro Motoki, Hiromi Yamamoto, Yoshitaka Iwanaga and Shunichi Miyazaki

Division of Cardiology, Department of Medicine, Faculty of Medicine,
Kinki University
(Director : Prof. Shunichi Miyazaki)

Abstract

Background : The left atrial appendage (LA-Ap) is one of the major sources of cardiac thrombus formation responsible for thromboembolism in patients with atrial fibrillation (AF). We hypothesized that the particular anatomical characteristics of the LA-Ap may facilitate thrombus formation.

Methods : Seventy-four AF patients underwent transesophageal echocardiography (TEE) and multi-detector CT (MDCT) examinations. These patients were divided into two groups, with and without systemic embolism (Emb) [Emb (+) group, 10 patients, male/female = 7/3; Emb (-) group, 64 patients, male/female = 51/13] . To evaluate the location of the LA-Ap in relation to the left atrium (LA), we determined four distinctive points on MDCT images using two carefully defined orthogonal sections: the superior summit of the mitral annulus (point-A), the anterior and posterior sites of the LA-Ap orifice (point-B and C), and the posterior LA (point-D). Next, we evaluated the relation of the geometrical intervals (A-B, B-C, C-D) to the prior thromboembolism.

Results : Using multivariate analysis, a shorter A-B interval was recognized as an independent factor positively associated with a history of thromboembolism.

Conclusion : The position of the LA-Ap orifice may affect the hemodynamic state of the LA-Ap, and anterior deviation of the LA-Ap orifice (low take-off of the LA-Ap) may be a risk factor for thrombus formation in LA-Ap and systemic embolism.

Keywords : atrial fibrillation, thromboembolism, left atrial appendage, multi-detector CT, transesophageal echocardiography

Introduction

Thromboembolism is the most serious clinical complication of atrial fibrillation (AF)¹⁻⁵. Antithrombotic therapy with warfarin or novel oral anticoagulants lowers the risk of clinical thromboembolism in AF patients with proper risk factors irrespective of the AF type (paroxysmal, persistent)¹. CHADS₂ [chronic heart failure, hypertension, age ≥ 75 years old, diabetes mellitus, history of stroke (doubled)]⁵, a scoring system widely used to evaluate the risk of thromboembolism, has been of considerable help in preventing systemic thromboembolism in patients with non-rheumatic AF. Yet even in patients classified as low risk by CHADS₂ (score ≤ 1), the annual event rates for systemic thromboembolism reach as high as 1.9% to 2.8%⁵, indicating that CHADS₂ has several limitations.

The left atrial appendage (LA-Ap) is one of the major sources of cardiac thrombus formation responsible for systemic thromboembolism in patients with AF⁶⁻⁸. Some studies using transesophageal echocardiography (TEE) have demonstrated a significant relationship between enlargement of the LA-Ap and thrombus formation⁹⁻¹¹. It remains uncertain, however, whether thromboembolic risk can be reliably determined by assessment of the size or morphology of the LA-Ap using TEE¹¹⁻¹³, multi-detector CT (MDCT) or magnetic resonance imaging (MRI)¹⁴⁻¹⁶. The aim of this study was to test the hypothesis that particular, but unknown anatomical characteristics of the LA-Ap may facilitate thrombus formation.

Methods

Patients

We retrospectively investigated 94 consecutive patients in whom both MDCT and TEE were performed more or less at the same time (within one month) in our hospital from April 2012 to June 2013. The main aim of these examinations was to rule out the presence of thrombus in LA-Ap before catheter ablation (ablation). Twenty patients were excluded from the study because 18 patients had undergone a previous session of ablation before the corresponding period and 2 patients had suffered thromboembolism more than three years earlier. Finally, 74 patients were enrolled in the study and divided into two groups, i.e., subjects with and without systemic embolism (Emb) before ablation [Emb (+) group; 10 patients, Emb (-) group; 64 patients] (Table 1).

All patients underwent appropriate anticoagulant therapy at the time of MDCT and TEE imaging. Warfarin was prescribed to 25 patients, and the target range of the PT-INR level was between 2.0 and 3.0 (1.6-2.6 in elderly patients, age ≥ 70).

Table 1. Clinical variables

	Emb (-) n = 64	Emb (+) n = 10	p Value
Age (years)	63.9 ± 10.3	61.5 ± 7.9	0.4791
Gender			0.4427
Male	51 (79.7)	7 (70.0)	
Female	13 (20.3)	3 (30.0)	
BMI (kg/m ²)	24.2 ± 4.8	25.1 ± 5.1	0.5830
Heart failure	8 (12.5)	2 (20.0)	0.6166
Hypertension	31 (48.4)	5 (50.0)	1.0000
Diabetes mellitus	11 (17.2)	2 (20.0)	1.0000
AF type			1.0000
Paroxysmal	37 (57.8)	6 (60.0)	
Persistent	27 (42.2)	4 (40.0)	
CHADS ₂	0.9 ± 0.9	0.9 ± 0.6	0.9750
0	25 (39.1)	2 (20.0)	
1	26 (40.6)	7 (70.0)	
2	8 (12.5)	1 (10.0)	
3	5 (7.8)	0 (0.0)	
4 – 6	0 (0.0)	0 (0.0)	
CHA ₂ DS ₂ -VASc	1.7 ± 1.3	1.7 ± 0.9	0.9659
0	12 (18.8)	1 (10.0)	
1	20 (31.3)	3 (30.0)	
2	15 (23.4)	4 (40.0)	
3	10 (15.6)	2 (20.0)	
4	5 (7.8)	0 (0.0)	
5	2 (3.1)	0 (0.0)	
6 – 10	0 (0.0)	0 (0.0)	

Data are presented as the mean ±SD or n (%).

Emb (-): group without a history of systemic embolism.

Emb (+): group with a history of systemic embolism.

AF: atrial fibrillation, BMI: body mass index.

The reported CHADS₂ and CHA₂DS₂-VASc scores were calculated before any thromboembolic event.

Clinical variables

The CHADS₂ score, CHA₂DS₂-VASc score¹⁷, and parameters listed in the scoring systems (chronic heart failure, hypertension, age, diabetes mellitus, stroke, vascular diseases, female gender) were evaluated to determine whether they were relevant factors for prior embolic events. The CHADS₂ score in Emb (+)

group was evaluated before the thromboembolic episode to clarify predictive factors of the first episode of thromboembolism, which indicates that double points of “stroke” in the CHADS₂ score were not counted in the Emb (+) group. Brain natriuretic peptide (BNP) and body mass index (BMI) were also assessed. The presence of malignant cancer or inflammatory disease known to facilitate coagulability was also investigated.

Transthoracic echocardiography (TTE)

Patients were imaged in the left lateral decubitus position with a commercially available system. Images were obtained in the parasternal and apical views (standard long-axis and 2- and 4-chamber images). Standard 2-D and color Doppler data triggered by the QRS complex were saved in cine-loop format. The LA dimension (LAD) was measured using a conventional long-axis view. The left ventricular (LV) end-diastolic dimension (LVDD) and LV ejection fraction (LVEF) were calculated from the conventional apical 2- and 4-chamber images with the biplane Simpson technique¹⁸. The following TTE parameters were compared between the two groups: LAD, LVDD, LVEF.

Transesophageal echocardiography (TEE)

TEE was performed using Philips Sonos 5500 with a single-plane probe equipped with a 5-MHz transducer^{19,21}. Sedation with 5-10 mg i.v. midazolam was used if necessary. The pharynx was anesthetized with topical lidocaine spray, and the probe was introduced into the esophagus with the patient lying on the left side. The LA-Ap was viewed from the basal short axis, with the tip of the probe slightly flexed to observe the whole LA-Ap. Three parameters were evaluated using TEE: the presence of thrombus in the LA-Ap, spontaneous echo contrast^{20, 21}, and emptying and filling flow velocities in the LA-Ap. The emptying and filling flow velocities of LA-Ap were measured by placing pulsed wave Doppler sample volume inside the base of the appendage²⁰. For patients in a state of AF during the procedure, the maximum emptying and filling flow velocities were measured in each of five subsequent cardiac cycles, and the values were averaged²⁰⁻²².

MDCT

Electrocardiographic-gated 64-slice MDCT (GE Healthcare) was performed by the test bolus tracking method²³. The scan parameters were as follows: 120 kV, 500-700 mA, 0.16 helical pitches, 350 msec gantry rotation time, 0.625 × 0.625mm slice thickness by interval. The slice thickness of the reconstruction was 0.625 mm, and reconstruction method was selected segment reconstruction or half reconstruction according to heart rate. The contrast agent (Iopamiron370, 0.8 ml/kg) was injected into the antecubital vein within 12 seconds using a power injector. In order to reduce the influence of geometrical movement of the mitral valve annulus through the cardiac cycle, we constructed a CT image at 75% of RR intervals. The data in the patients with atrial fibrillation during CT examination might be influenced by a variation of R-R intervals.

The morphology and location of the LA-Ap in relation to the LA were evaluated using Aze Virtual Place

Fujin (Aze Ltd., Tokyo, Japan)²⁴, a commercially available software application designed to make exact geometrical measurements of MDCT images. Because the 3-D structure of LA-Ap is so complicated, exact determination of the volume of LA-Ap is difficult, and challenges to classify a LA-Ap configuration is much subjective. In order to perform highly quantitative evaluation, we have created new methods on MDCT images as shown in Figure 1 and 2. To begin, a distinctive “standard line” was defined for the left cardiac chambers from the LV apex to the middle of the mitral annulus (MA middle). The LV apex was easily identified using three different orthogonal sections of CT images. Several sagittal sections containing the point of the LV apex were then constructed, and the slice with the maximum MA diameter was selected. The MA middle in the selected slice was set as the central point of the MA, and the “standard line” between the LV apex and MA middle (Figure 1) was created. Frontal sections were constructed at the orthogonal axis with the standard line to demonstrate the proximal (anterior) and distal (posterior) sites of the LA-Ap orifice and posterior LA wall (Figure 2).

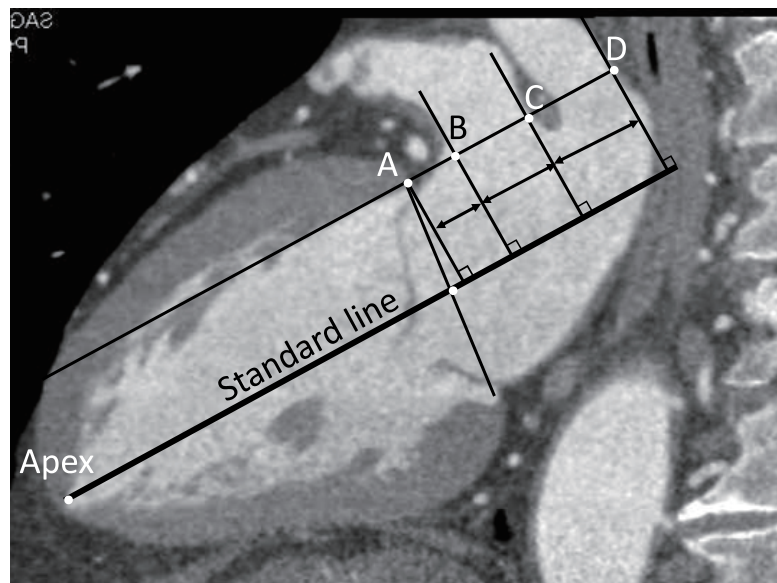

Figure 1 . Definition of four distinct points (A to D) on sagittal section of multi-detector CT Representative sagittal section of multi-detector CT image in which we defined four distinct points (A to D). Several sagittal sections containing the point of the LV apex were constructed, and the slice with the maximum diameter of mitral annulus (MA) was selected. On this image, the MA middle in the selected slice was set as the central point of the MA, and the “standard line” between the LV apex and MA middle was created. Each point indicates mitral annulus (point A), the anterior and posterior sites of LA-Ap orifice (point B and C), and the posterior site of LA (point D) respectively. The distance between each pair of points, (A-B, B-C, and C-D) was measured by projecting to the standard line (arrows). The detailed methods to identify the points B and C are described in Figure 2.

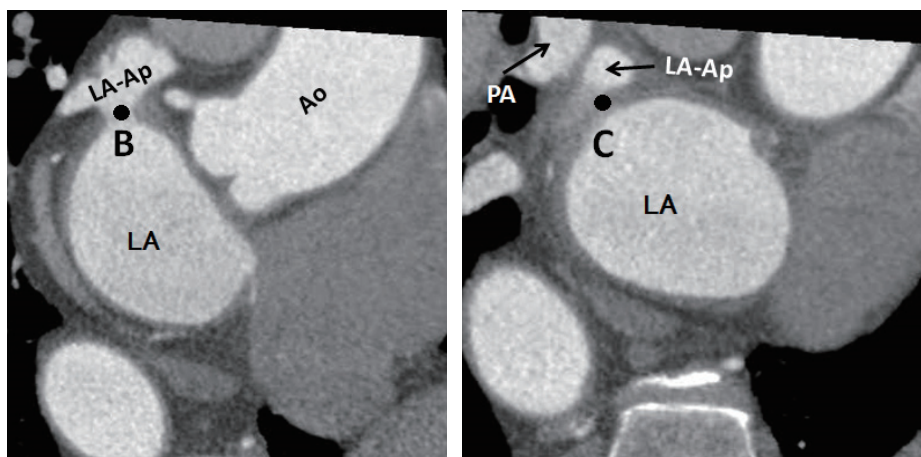

Figure 2 . Determination of points B and C on frontal section of multi-detector CT

Frontal sections of multi-detector CT image were constructed at the orthogonal axis with “standard line” (shown in Figure 1) to detect the proximal (anterior) and distal (posterior) sites of the LA-Ap orifice (points B and C). We determined point B where LA-Ap and left atrium merged (left panel), and determined point C where LA-Ap and the left atrium become separated (right panel).

LA-Ap: left atrial appendage, LA: left atrium, Ao: aorta,
PA: pulmonary artery.

Finally, four distinct points, namely, the summit (most superior site) of the mitral annulus (point A), the anterior and posterior sites of the LA-Ap orifice (points B and C), and the posterior site of the LA (point D), were constructed. The distance between each pair of points, (A-B, B-C, and C-D) was measured by projecting to the standard line (Figure 1), and these intervals were evaluated as the corresponding factor for previous episodes of thromboembolism.

LA-Ap position and blood flow in LA-Ap

To confirm the relationship between the LA-Ap position and blood flow within the LA-Ap, three geometrical intervals (A-B, B-C, C-D in Figure 1) with the LA-Ap flow velocity were evaluated by TEE in 23 patients during AF [19 in the Emb (-) group and 4 in the Emb (+) group; heart rate <120 beats /min, normal LV function] . The relationship between the average emptying or filling flow velocities of LA-Ap and three geometrical parameters was investigated. Patients with heart rate >120 beats/min and LVEF <50% were excluded from this evaluation because increased heart rate^{25, 26} and LV dysfunction²⁷⁻³¹ are well known to decrease the blood flow of the LA-Ap during AF.

Diagnosis of stroke and thromboembolism

Based on the MONICA project³², stroke was defined as rapidly developed signs of focal (or global) disturbance of cerebral function lasting >24 hours (unless interrupted by surgery or death), with no apparent nonvascular cause. The diagnosis of embolic cerebral infarction is based on the symptoms [abrupt

onset, completion of the neurologic deficits within a few minutes, and little to no disturbance of consciousness at the onset] and findings [brain infarction in the CT or MRI examination, together with a detectable source of the embolus (e.g., AF)]. Systemic thromboembolism is defined as acute ischemic symptoms in any of the general organs, together with a definite infarcted region and a particular vascular supply on CT or MRI imaging.

Measurements and Statistical analysis

All data in MDCT, TTE, and TEE were measured and analyzed without knowledge of the patient grouping.

First, using univariate logistic regression analysis, we searched for factors associated with the occurrence of thromboembolism. Next, we performed multivariate logistic regression analysis using variables with $p < 0.05$ in the first univariate analysis and other several parameters which may relate to anatomical characteristics of LA-Ap, and CHADS₂ score were included as independent factors. The ability of the independent factor to discriminate patients with and without history of thromboembolism was assessed using the area under the receiver-operating characteristic (ROC) curve (AUC). An AUC equal to 1.0 indicates perfect discrimination. Third and finally, we examined the relationship between the independent factors and LA-Ap emptying and filling flow velocities by scatter and coefficients.

Differences between the two groups in categorical and continuous variables were detected with Fisher's exact test and Student's t-test, respectively.

Results

Clinical variables

Clinical variables are shown in Table 1. The two groups were similar with respect to age, gender, BMI, heart failure, hypertension, diabetes mellitus, AF type (paroxysmal or persistent), CHADS₂, CHA₂DS₂-VASc, and BNP. These variables were also not found to be related to thromboembolism including even the CHADS₂ score in univariate analysis. In the Emb (+) group, 8 patients had brain infarction (stroke), 1 had renal infarction, and 1 had myocardial infarction. No malignant cancer or inflammatory disease known to facilitate coagulability was observed in either group.

TTE, TEE and MDCT data

The parameters of TTE and TEE examinations are presented in Table 2. The two groups were similar with respect to LAD, LVDD, LVEF, presence of thrombus and spontaneous echo contrast in LA-Ap. No variables in univariate analysis were found to be related to thromboembolism.

Among three measured MDCT indices in the LA, univariate analysis showed that the A-B interval (from the MA summit to the anterior site of the LA-Ap orifice) was significantly related to a history of

thromboembolism [odds ratio (OR) 0.65, 95% confidence interval (CI) 0.43 to 0.90, $p = 0.0081$]. This suggests that the location of the anterior site of the LA-Ap orifice deviates more anteriorly (defined as a “low take-off” of the LA-Ap). The sagittal diameter between the anterior and posterior sites of the LA-Ap orifice (B-C) and between the posterior orifice of the LA-Ap and posterior site of the LA (C-D interval) did not relate to a history of thromboembolism. In comparison of the A-B, B-C, and C-D intervals between Emb (+) and Emb (-) groups, only the A-B interval in Emb (+) group was significantly shorter than that in Emb (-) group (8.7 ± 1.6 mm vs 10.7 ± 2.5 mm; $p = 0.0127$, 18.7 ± 4.6 mm vs 16.2 ± 3.8 mm; ns, 27.2 ± 9.2 mm vs 24.0 ± 6.2 mm; ns, respectively, Figure 3). AUC was calculated to assess the capability of A-B interval to discriminate patients with and without history of thromboembolism. As shown in Figure 4, AUC of A-B interval was 0.75 which indicates that A-B interval has moderate accuracy for the history of thromboembolism.

Relationship between the A-B interval and flow velocity in the LA-Ap

Figure 5 shows the relationship between the A-B interval and the averaged LA-Ap flow velocities during AF (emptying and filling) in 23 patients with or without a history of thromboembolism. The A-B interval significantly correlates to both the averaged emptying and filling flow velocities in the LA-Ap during AF ($R = 0.5700$, $p = 0.0045$, and $R = 0.4781$, $p = 0.0210$, respectively). This demonstrates that a low take-off of the LA-Ap orifice may result in decreased blood flow within the LA-Ap during AF.

Table 2. Echocardiography data

	Emb (-) n = 64	Emb (+) n = 10	p Value
Transthoracic echocardiography			
LAD (mm)	40.7 ± 6.1	41.9 ± 5.3	0.5649
LVDd (mm)	48.5 ± 4.1	51.0 ± 5.1	0.0898
LVEF (%)	65.0 ± 7.9	67.8 ± 6.7	0.2904
Transesophageal echocardiography			
Spontaneous echo contrast	10 (15.6)	1 (10.0)	1.0000

Data are presented as the mean \pm SD or n (%),
 Emb (-): group without a history of systemic embolism,
 Emb (+): group with a history of systemic embolism,
 LAD: left atrial dimension , LVDd: left ventricular end-diastolic dimension ,
 LVEF: left ventricular ejection fraction

Multivariate analysis (Table 3)

As the A-B interval was the only parameter in univariate analysis significantly related to a history of thromboembolism, we performed multivariate analysis using the A-B interval, other several parameters which may relate to anatomical characteristics of LA-Ap (B-C and C-D intervals and LAD), and CHADS₂ score. In this latter analysis, the A-B interval was recognized as an independent factor related to a history of thromboembolism [OR 0.66, 95% CI 0.40 to 0.97, p=0.0361] .

Table 3. Multivariate logistic regression analysis

	OR (95% CI)	p Value
A-B interval	0.66 (0.40 – 0.97)	0.0361
B-C interval	1.14 (0.92 – 1.45)	0.2301
C-D interval	1.07 (0.97 – 1.19)	0.1864
LAD	1.01 (0.87 – 1.18)	0.9246
CHADS₂	0.74 (0.26 – 1.79)	0.5221

OR: odds ratio , CI: confidence interval , LAD: left atrial dimension

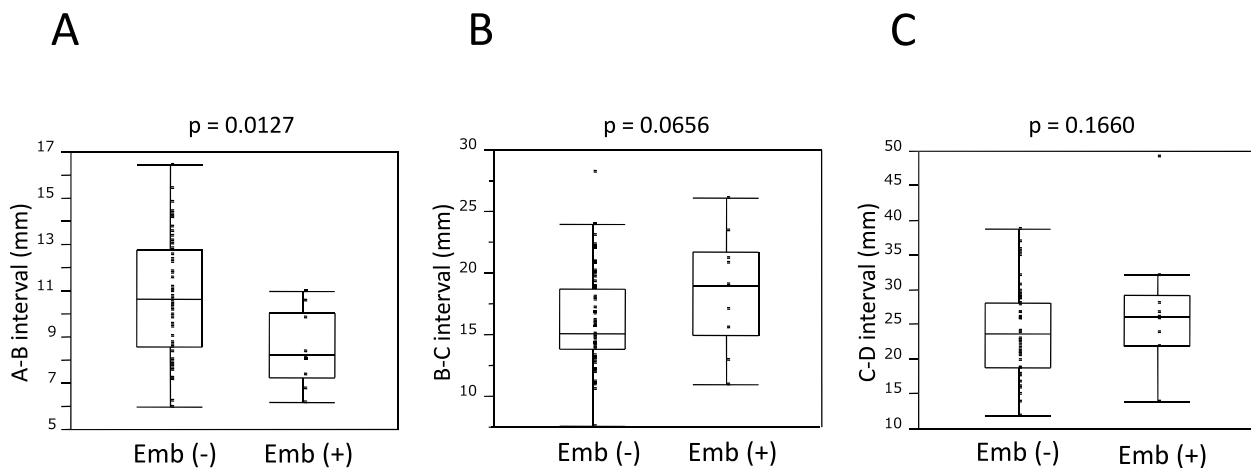

Figure 3. Comparison of the A-B, B-C, C-D intervals between the two groups

Comparison of the A-B, B-C, and C-D intervals between the two groups. The A-B interval in Emb (+) group was significantly shorter than that in Emb (-) group (panel A), but B-C and C-D intervals were not significantly different between the two groups (panel B and C, respectively).

Emb (+) : group with a history of systemic embolism,

Emb (-) : group without a history of systemic embolism

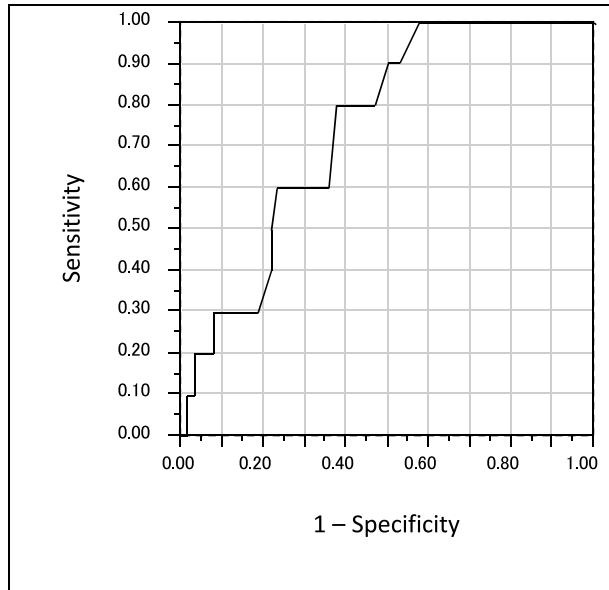

Figure 4. Area under the receiver operating characteristic (ROC) curve (AUC) to determinate patients with and without history of thromboembolism
 AUC was calculated to assess the capability of A-B interval to discriminate patients with and without history of thromboembolism. AUC of A-B interval was 0.75 which indicates that A-B interval has moderate accuracy for the history of thromboembolism. Using a cutoff level of 9.9mm, A-B interval predicted systemic thromboembolism with a sensitivity of 80% and specificity of 62.5%.

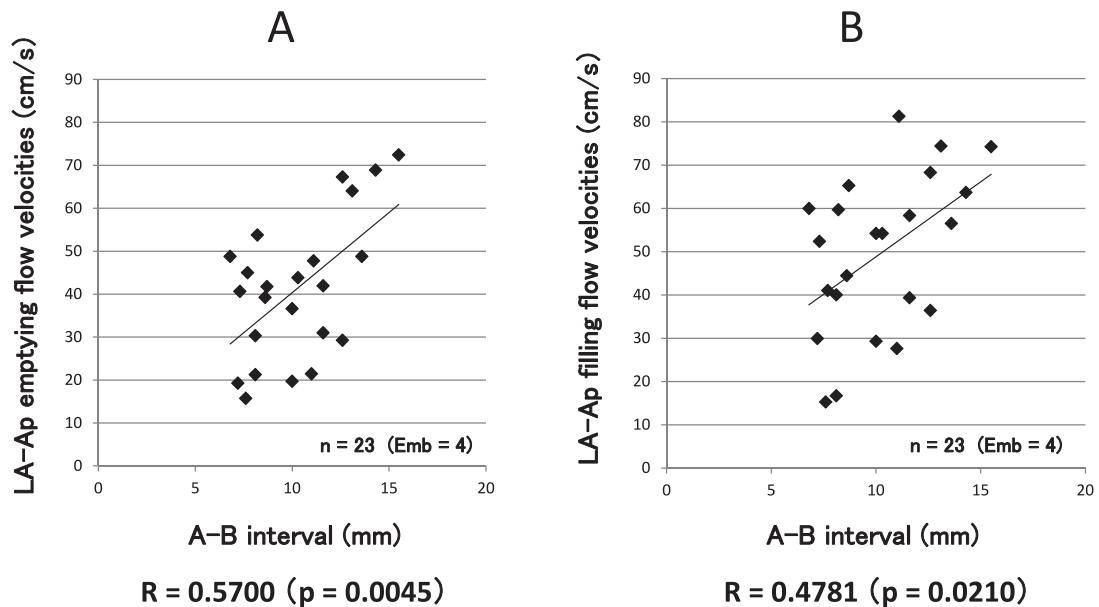

Figure 5. The relationship between the A-B interval and averaged LA-Ap flow velocities during AF
 Figure 5 shows the relationship between the A-B interval and averaged LA-Ap flow velocities during AF (emptying in panel A and filling in panel B) in 23 patients irrespective of a history of thromboembolism. The A-B interval significantly correlates to both the averaged emptying and filling flow velocities in LA-Ap during AF ($R = 0.5700$, $p = 0.0045$, and $R = 0.4781$, $p = 0.0210$, respectively).
 AF: atrial fibrillation, LA-Ap: left atrial appendage,
 Emb: group with a history of systemic embolism, R: correlation coefficient

Discussion

This study demonstrated one major finding: the position of the LA-Ap orifice may affect the hemodynamic state of the LA, in particular, anterior deviation of the LA-Ap orifice (low take-off of the LA-Ap) is a risk factor for thrombus formation in the LA-Ap and thromboembolism. We also confirmed that the distance from the summit of the MA to the anterior orifice of the LA-Ap (the A-B interval) was positively related to the flow velocity in the LA-Ap during AF rhythm.

Anatomical characteristics of the LA-Ap in patients with AF and thromboembolism

The first detailed description of the varied morphology of the LA-Ap in AF patients was provided by Ernst et al.³³, who studied the morphology of the LA-Ap in 220 cases using synthetic resin casts made at necropsy. Compared with the casts from patients who had been in sinus rhythm, the casts from the patients who had been in AF were larger and had larger orifices and fewer branches. While they found the LA-Ap to be significantly larger in the patients with thrombus, they were unable to demonstrate a clear relationship between the size of the LA-Ap and a history of thromboembolism. The characteristics of their patients were different from those of ours, and many of their patients had heart failure or mitral stenosis.

The advance of imaging technologies such as TEE, MDCT and MRI allows noninvasive methods to perform more precise quantitative analysis of the LA-Ap size in relation to thromboembolism. Several clinical studies have reported that LA-Ap dilatation from two-dimensional (2-D) images in TEE relates to thrombus formation⁹⁻¹¹, yet no other studies using 2-D imaging by TEE have found a significant role of LA-Ap enlargement in the subsequent occurrence of thromboembolism^{12, 13} or the presence of LA-Ap thrombus¹². We know from these discordant results that 2-D images by TEE for highly complicated configurations of LA-Ap provide no promising hints about the particular morphology of LA-Ap suggestive of thromboembolic risk¹⁶.

Beinart et al.¹⁷ investigated the features of LA-Ap using MRI, and they reported that the LA-Ap volume, LA-Ap depth and long and short axes of the LA-Ap neck were larger in patients with prior embolic events. In contrast, Di Biase et al.¹⁴ found no significant relationship between the LA-Ap size and the risk of thromboembolism by measuring the volume of the LA-Ap using MDCT and MRI. This discrepancy in results may be due to methodological differences or the non-standardized definition of the boundary between the LA-Ap and LA. Di Biase et al.¹⁴ meanwhile used MDCT/MRI images to classify the morphologies of the LA-Ap in patients with AF into four different types. Based on their classification, they proposed that patients with a particular LA-Ap morphology were significantly more likely to suffer an embolic event. While their method for determining the specific LA-Ap shape indicative of risk of embolic events was intriguing and unique, it failed to provide a quantitative evaluation of the LA-Ap.

In this study we established a novel method to evaluate the particular anatomical characteristics of the LA-Ap and demonstrated that low take-off of the LA-Ap may be a risk factor for thromboembolism. Our

method can clearly determine the landmarks of LA-Ap and LA and provide more quantitative analysis.

A-B interval and flow velocity of the LA-Ap.

In our study we found that low take-off of the LA-Ap may cause thromboembolic episodes in patients with AF, possibly in relation to decreased blood flow of the LA-Ap during AF. Clinical studies using TEE revealed a significant positive relationship between flow velocity in the LA-Ap and thromboembolic events^{11, 13}. Low take-off of the LA-Ap may prolong the current pathway between the left superior pulmonary vein and LA-Ap, and thereby reduce blood flow within the LA-Ap during AF.

Fyrenius et. al.³⁴ reported that vortex blood formation, which is mainly created by blood flow from the left pulmonary veins into the left atrium, has beneficial effects in avoiding left atrial blood stasis. In the situation of AF, the absence of contraction of atrium and LA-Ap may result in a significant blood stasis in LA-Ap, especially in patients with longer distance between LA-Ap and left superior pulmonary vein.

Additional findings in our study, e.g., the significant relationship between the A-B interval (MA to the anterior orifice of the LA-Ap) and the flow velocities in LA-Ap during AF, support our main results.

Clinical implications

The indication of anticoagulant therapy for AF patients with CHADS₂ score ≤ 1 is still controversial³⁵. The “low take-off” feature of the LA-Ap can be used as a novel independent index to predict the risk of thromboembolism and provide better informed choices for anticoagulant therapy, especially in patients with non-valvular AF and a low CHADS₂ or CHA₂DS₂-VASc score.

Limitations of this study

There were two major limitations of this study. First, the retrospective study design may have created bias, as we only enrolled patients for whom ablation had been scheduled. Compared to general patient’s background of AF, our study includes younger and/or healthier patients, less female gender, and more paroxysmal type of AF.

Second, there was a certain amount of periodical discrepancy between the time of CHADS₂ evaluation and the imaging examinations in Emb (+) group. To minimize this gap, we exclude two patients in whom thromboembolism had occurred more than three years before the image diagnosis. Although a shorter interval would have been preferred, several studies have shown that an increase in LA size in patients with AF tends to be insignificant during several years follow up³⁶⁻³⁸.

Acknowledgments

We thank Yasutaka Chiba, PhD (Clinical Research Center, Faculty of Medicine, Kinki University, Osakasayama, Osaka) for his excellent support of the statistical analysis.

References

1. Laupacis A, et al. (1994) Risk factors for stroke and efficacy of antithrombotic therapy in atrial fibrillation. Analysis of pooled data from five randomized controlled trials. *Arch Intern Med* 154:1449-1457
2. Albers GW (1994) Atrial Fibrillation and Stroke Three New Studies, Three Remaining Questions. *Arch Intern Med* 154:1443-1448
3. Fuster V, et al. (2001) ACC/AHA/ESC Guidelines for the Management of Patients With Atrial Fibrillation:Executive Summary A Report of the American College of Cardiology/American Heart Association Task Force on Practice Guidelines and the European Society of Cardiology Committee for Practice Guidelines and Policy Conferences (Committee to Develop Guidelines for the Management of Patients With Atrial Fibrillation) . *Circulation* 104:2118-2150
4. Hirsh J, Guyatt G, Albers GW, Schünemann HJ (2004) The Seventh ACCP Conference on Antithrombotic and Thrombolytic Therapy Evidence-Based Guidelines. *CHEST* 126:172S-173S
5. Gage BF et al. (2001) Validation of Clinical Classification Schemes for Predicting Stroke Results From the National Registry of Atrial Fibrillation. *JAMA* 285:2864-2870
6. Blackshear JL, Odell JA (1996) Appendage obliteration to reduce stroke in cardiac surgical patients with atrial fibrillation. *Ann Thorac Surg* 61:755-759
7. Aberg H (2009) Atrial Fibrillation. I. A Study of Atrial Thrombosis and Systemic Embolism in a Necropsy Material. *Acta Med Scand* 185:373-379
8. Stoddard MF, Dawkins PR, Prince CR, Ammash NM (1995) Left Atrial Appendage Thrombus Is Not Uncommon in Patients With Acute Atrial Fibrillation and a Recent Embolic Event:A Transesophageal Echocardiographic Study. *J Am Coll Cardiol* 25:452-459
9. Pollick C, Taylor D (1991) Assessment of left atrial appendage function by transesophageal echocardiography. Implications for the development of thrombus. *Circulation* 84:223-231
10. Rubin DN, Katz SE, Riley MF, Douglas PS, Manning WJ (1996) Evaluation of left atrial appendage anatomy and function in recent-onset atrial fibrillation by transesophageal echocardiography. *Am J Cardiol* 78:774-778
11. Kato H, Nakanishi M, Maekawa N, Ohnishi T, Yamamoto M (1996) Evaluation of Left Atrial Appendage Stasis in Patients With Atrial Fibrillation Using Transesophageal Echocardiography With an Intravenous Albumin-Contrast Agent. *Am J Cardiol* 78:365-369
12. González-Torrecilla E, et al. (2000) Predictors of Left Atrial Spontaneous Echo Contrast and Thrombi in Patients With Mitral Stenosis and Atrial Fibrillation. *Am J Cardiol* 86:529-534
13. Kamp O, Verhorst PM, Welling RC, Visser CA (1999) Importance of left atrial appendage flow as a predictor of thromboembolic events in patients with atrial fibrillation. *Eur Heart J* 20:979-985

14. Di Biase L, et al. (2012) Does the Left Atrial Appendage Morphology Correlate With the Risk of Stroke in Patients With Atrial Fibrillation? Results From a Multicenter Study. *J Am Coll Cardiol* 60:531-538
15. Burrell LD, Horne BD, Anderson JL, Muhlestein JB, Whisenant BK (2013) Usefulness of Left Atrial Appendage Volume as a Predictor of Embolic Stroke in Patients With Atrial Fibrillation. *Am J Cardiol* 112:1148-1152
16. Beinart R, et al. (2011) Left Atrial Appendage Dimensions Predict the Risk of Stroke/TIA in Patients With Atrial Fibrillation. *J Cardiovasc Electrophysiol* 22:10-15
17. Lip GY, Nieuwlaat R, Pisters R, Lane DA, Crijns HJ (2010) Refining clinical risk stratification for predicting stroke and thromboembolism in atrial fibrillation using a novel risk factor-based approach:the euro heart survey on atrial fibrillation. *CHEST* 137:263-272
18. Lang RM, et al. (2006) Recommendations for chamber quantification. *Eur J Echocardiogr* 7:79-108
19. Shanewise JS, et al. (1999) ASE/SCA Guidelines for Performing a Comprehensive Intraoperative Multiplane Transesophageal Echocardiography Examination:Recommendations of the American Society of Echocardiography Council for Intraoperative Echocardiography and the Society of Cardiovascular Anesthesiologists Task Force for Certification in Perioperative Transesophageal Echocardiography. *J Am Soc Echocardiogr* 12:884-900
20. Santiago D, et al. (1994) Left atrial appendage function and thrombus formation in atrial fibrillation-flutter:A transesophageal echocardiographic study. *J Am Coll Cardiol* 24:159-164
21. Antonielli E, et al. (2002) Clinical value of left atrial appendage flow for prediction of long-term sinus rhythm maintenance in patients with nonvalvular atrial fibrillation. *J Am Coll Cardiol* 39:1443-1449
22. Agmon Y, Khandheria BK, Gentile F, Seward JB (1999) Echocardiographic assessment of the left atrial appendage. *J Am Coll Cardiol* 34:1867-1877
23. Yamaguchi T, Takahashi D (2009) Development of Test Bolus Tracking Method and Usefulness in Coronary CT Angiography. (in Japanese) *Nihon Hoshasen Gijutsu Gakkai Zasshi* 65:1032-1040
24. Shimamoto R, et al. (2007) A new method for measuring coronary artery diameters with CT spatial profile curves. *Radiography* 13:44-50
25. Agmon Y, et al. (2000) Left Atrial Appendage Flow Velocities in Subjects With Normal Left Ventricular Function. *Am J Cardiol* 86:769-773
26. Noda T, et al. (1996) Effects of Heart Rate on Flow Velocity of the Left Atrial Appendage in Patients with Nonvalvular Atrial Fibrillation. *Clin Cardiol* 19:295-300
27. Tuluce SY, et al. (2010) Assessment of Left Atrial Appendage Function during Sinus Rhythm in Patients with Hypertrophic Cardiomyopathy:Transesophageal Echocardiography and Tissue Doppler Study. *J Am Soc Echocardiogr* 23:1207-1216

28. Fatkin D, Feneley MP (1996) Patterns of Doppler-measured blood flow velocity in the normal and fibrillating human left atrial appendage. *Am Heart J* 132:995-1003
29. Handke M, et al. (2005) Left Atrial Appendage Flow Velocity as a Quantitative Surrogate Parameter for Thromboembolic Risk: Determinants and Relationship to Spontaneous Echocontrast and Thrombus Formation—A Transesophageal Echocardiographic Study in 500 Patients with Cerebral Ischemia. *Am Soc Echocardiogr* 18:1366-1372
30. Vural A, et al. (2005) Effect of cardiac resynchronization therapy on left atrial appendage function and pulmonary venous flow pattern. *Int J Cardiol* 102:103-109
31. Li YH, et al. (1999) Decreased left atrial appendage function is an important predictor of elevated left ventricular filling pressure in patients with congestive heart failure. *Int J Cardiol* 68:39-45
32. Thorvaldsen P, Asplund K, Kuulasmaa K, Rajakangas AM, Schroll M (1995) Stroke Incidence, Case Fatality, and Mortality in the WHO MONICA Project. *World Health Organization Monitoring Trends and Determinants in Cardiovascular Disease. Stroke* 26:361-367
33. Ernst G, et al. (1995) Morphology of the left atrial appendage. *Anat Rec* 242:553-561
34. Fyrenius A, et al. (2001) Three dimensional flow in the human left atrium. *Heart* 86:448-455
35. Daniel E.S, et al. (2009) The net clinical benefit of warfarin anticoagulation in atrial fibrillation. *Ann Intern Med.* 151:297-305
36. Suarez GS, Lampert S, Ravid S, Lown B (1991) Changes in Left Atrial Size in Patients with Lone Atrial Fibrillation. *Clin. Cardiol* 14:652-656
37. Tsai LM, Chao TH, Chen JH (2000) Association of Follow-up Change of Left Atrial Appendage Blood Flow Velocity With Spontaneous Echo Contrast in Nonrheumatic Atrial Fibrillation. *CHEST* 117:309-313
38. Veinot JP, et al. (1997) Anatomy of the Normal Left Atrial Appendage A Quantitative Study of Age-Related Changes in 500 Autopsy Hearts: Implications for Echocardiographic Examination. *Circulation* 96:3112-3115

